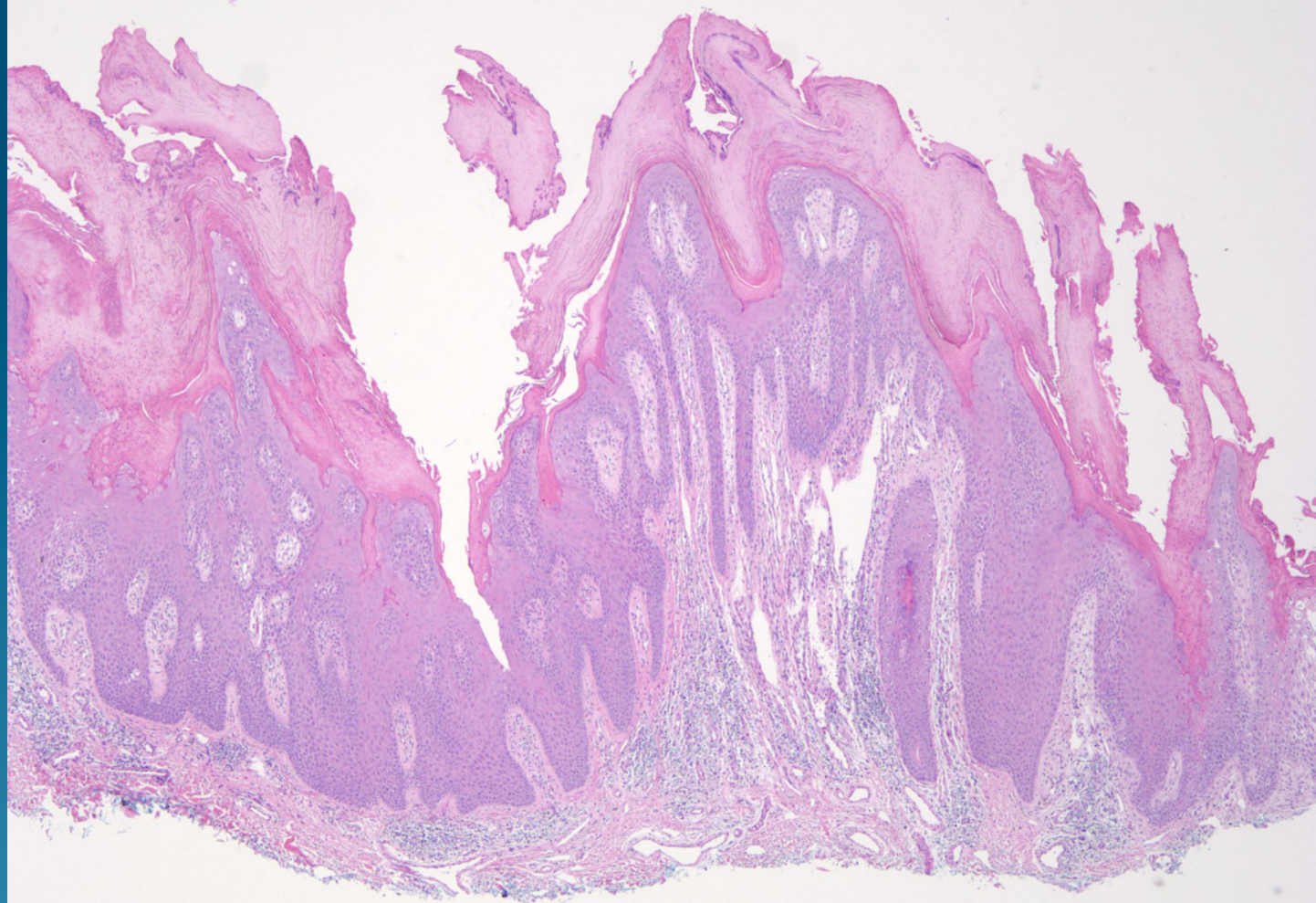
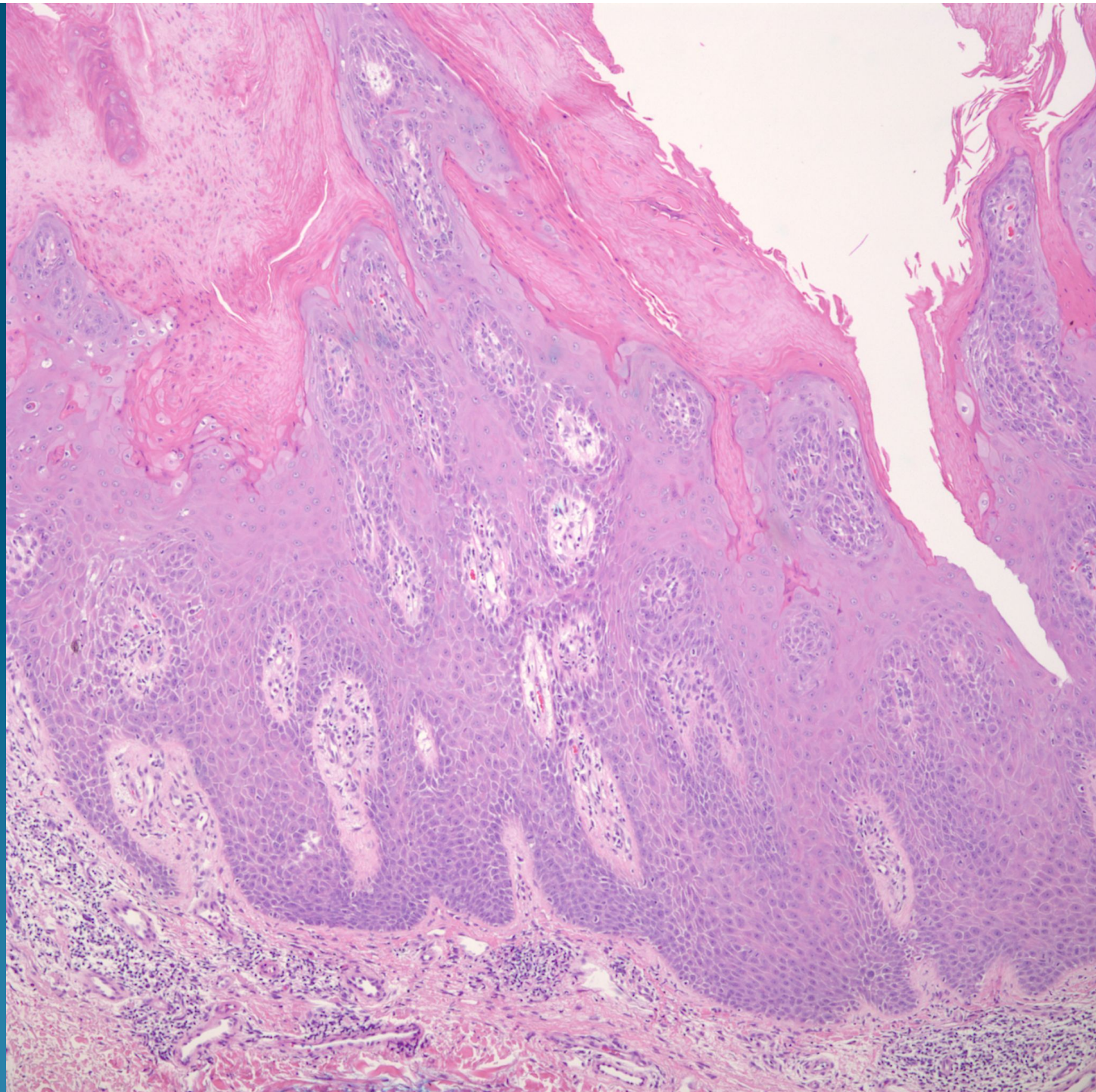
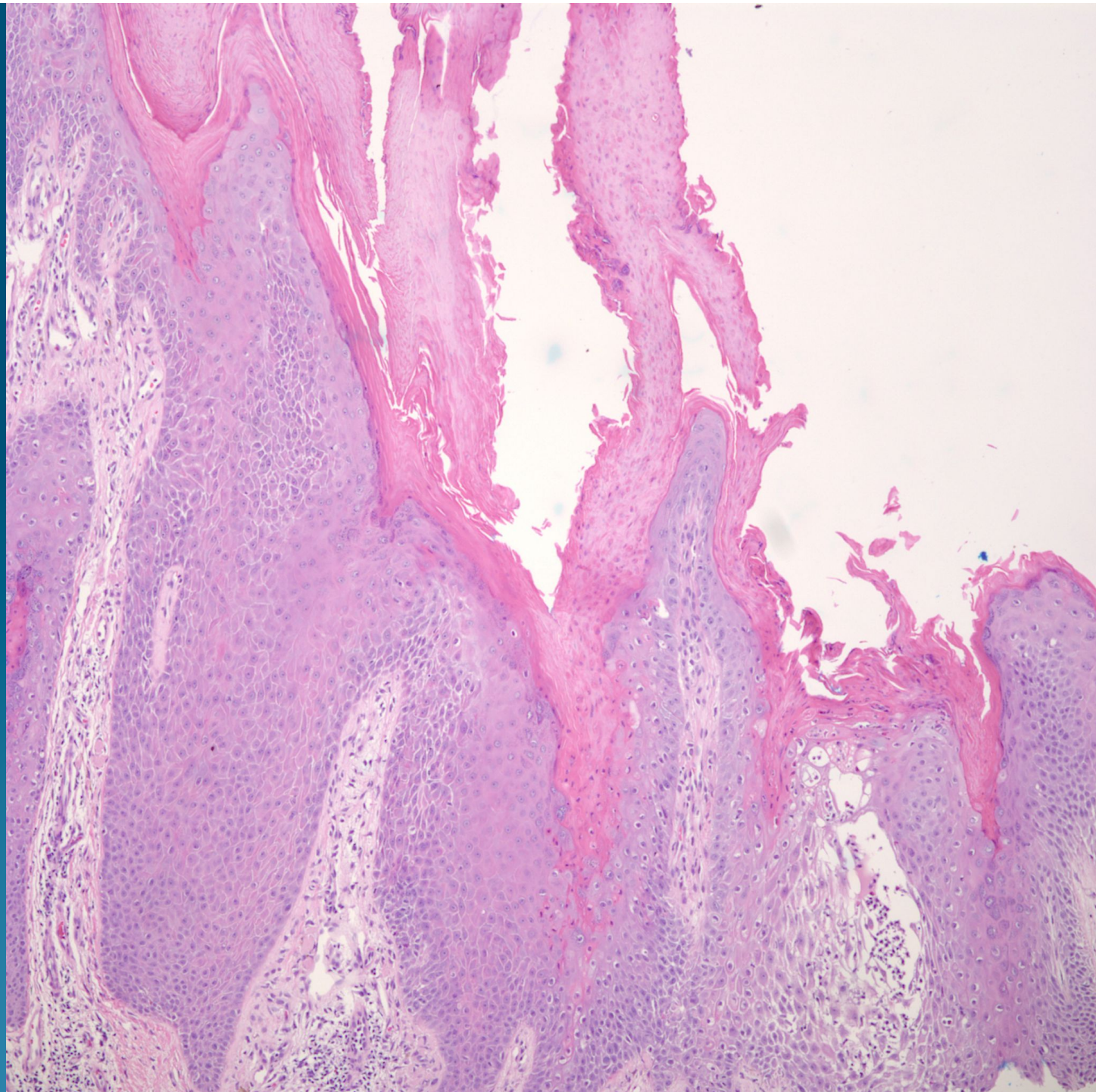
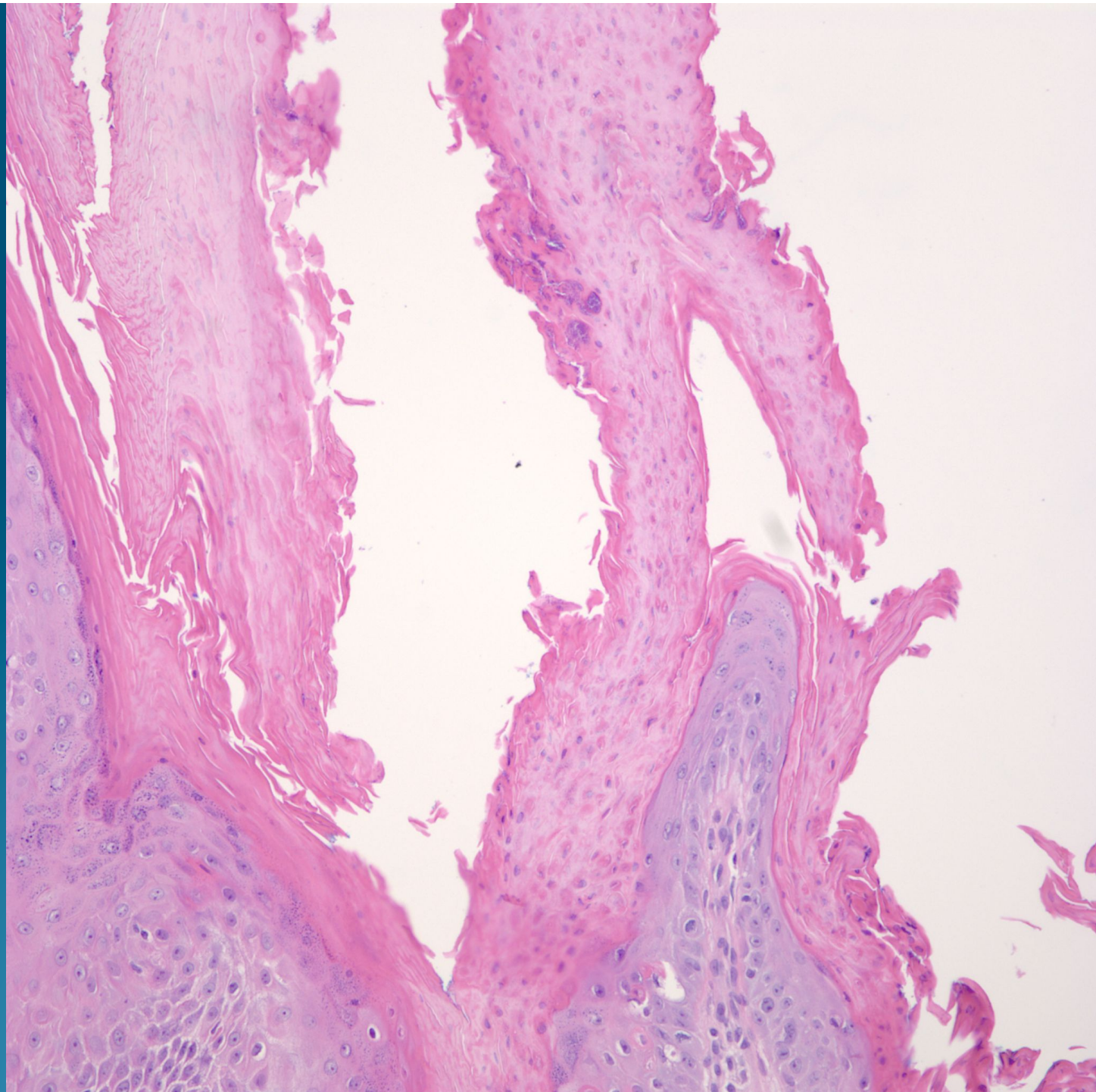
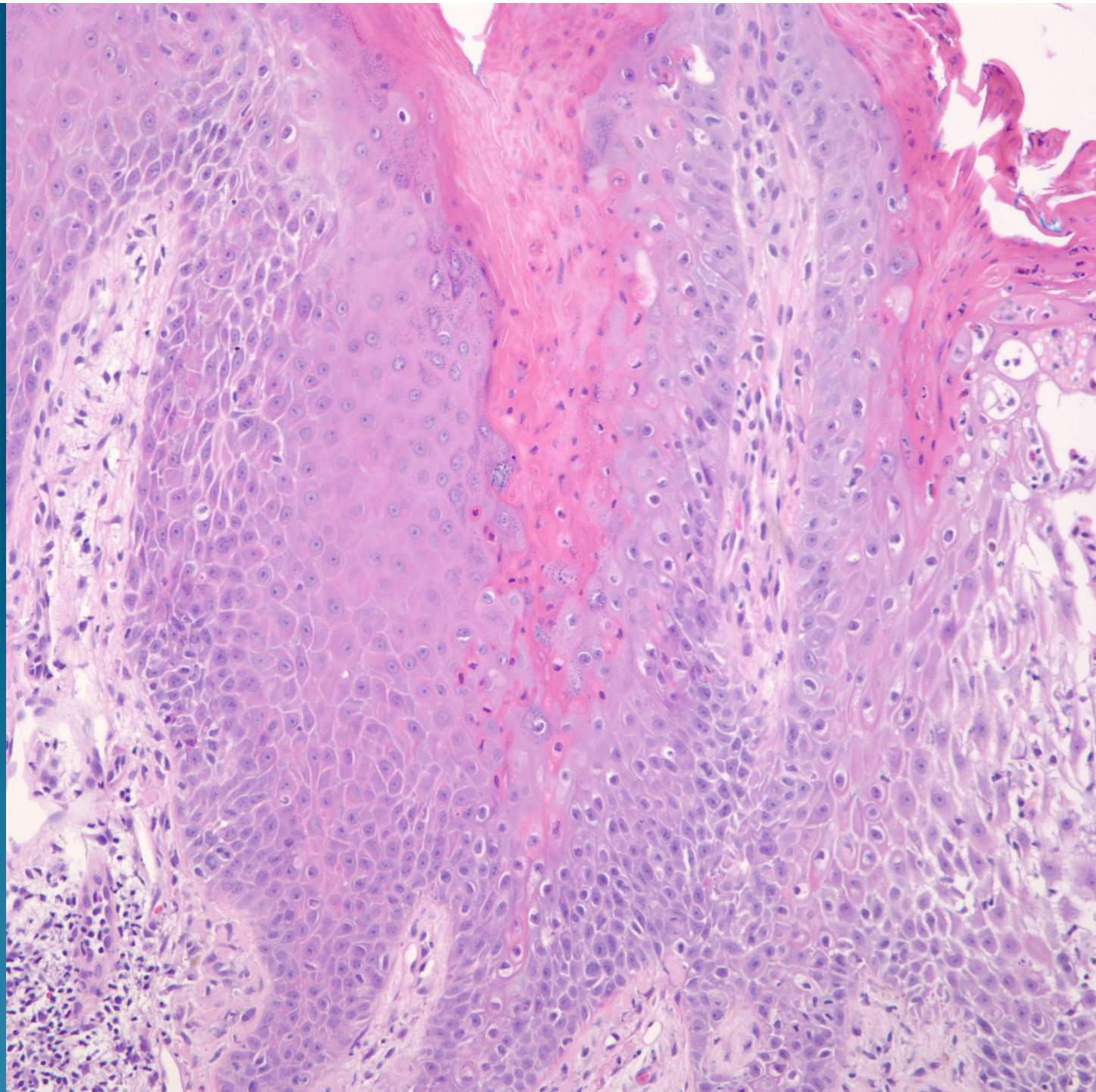


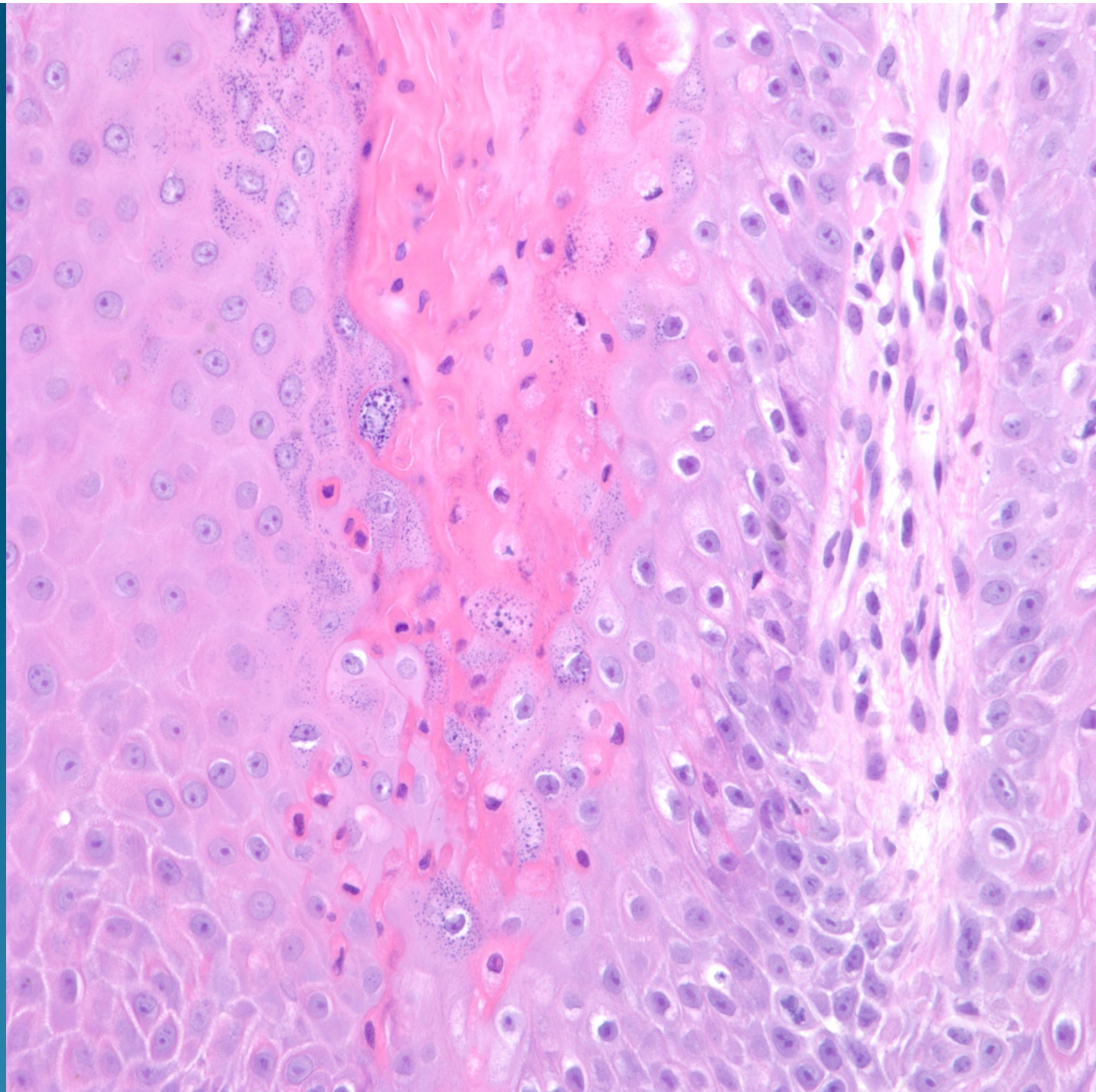










What is the best diagnosis?

- A. Inflamed seborrheic keratosis
- B. Inflamed verruca vulgaris
- C. Invasive squamous cell carcinoma
- D. Bowen's disease
- E. Porokeratosis of Mibelli

Porokeratosis of Mibelli

Pearls



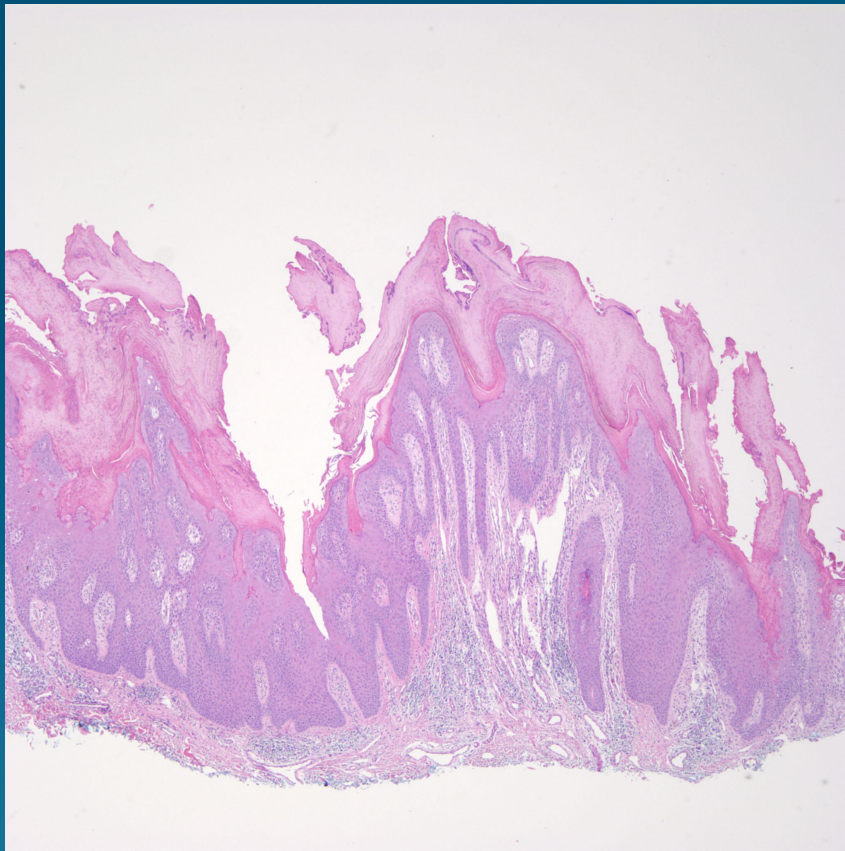

- Variable hyperplasia, may resemble verruca or seborrheic keratosis
- Minimal cytologic atypia
- Look for cornoid lamella